Discussion of external and visceral Grey-Zone anomalies:

Reclassification due to new knowledge

Berlin 2011

Definitions (Berlin 1998)

Malformation

 A permanent structural change that is likely to adversely affect the survival or health of the species under investigation

Variation

 A change that occurs within the normal population under investigation and is unlikely to adversely affect survival or health

Criteria (Berlin 1998)

Adversity (Harmfulness)

Permanence

Occurrence in normal population

Criteria

Adversity (Harmfulness)

- Permanence
 - some permanent changes are not harmful
 - a permanent change that is harmful to the animal might not be harmful in man
- Occurrence in normal population
 - occurrence in controls and/or adult population ('frequency' in controls was not one the main criteria in Berlin 1998 but I think people tend to consider it because it is another way of looking a potential for adversity - if a change is seen frequently in a control population, we assume that it is less likely to be harmful)

Adversity (Harmfulness)

How do we obtain new knowledge about this?

- 1. Research into post-natal consequences
 - Information from older animals
 - Information concerning extrapolation to man
- 2. Improved laboratory work (to provide better information for assessors)
 - Maintenance of historical data
 - Better descriptive terminology (including terms to denote severity)
 - Method development (better characterization of findings to give more information on severity)

Adversity (Harmfulness)

- Severity grading (Berlin 2007) in descriptive terminology
 - Useful tool to reduce the problems of the Grey-Zone
 - can use different words to denote different gradings of the same observation
 - eg dilated brain ventricle, hydrocephaly
 - can be the same term with different severity words
 - eg dilated brain ventricle slight, dilated brain ventricle severe

Grey-Zone findings that, with the use of severity terms, can be re-classified as malformation or variation

External

- Domed head
- Malpositioned pinna
- Misshapen nose
- Short trunk

Visceral

- Retinal fold
- Malpositioned nasal septum
- Small aortic valve
- Dilated aorta
- Narrow aortic arch
- Short intestine

Other findings that can be re-classified as malformation or variation?

- Forelimb flexures
 - knowledge of cause and post-natal prognosis (permanence)
- Situs inversus
 - lack of adversity
- Retro-oesophageal subclavian artery
 - lack of adversity
 - also, frequency in controls (better lab recognition could be an issue here)

Adversity (Harmfulness)

How do we obtain new knowledge about this?

- 1. Research into post-natal consequences (and cause)
 - Information from older animals
 - Information concerning extrapolation to man
- 2. Improved laboratory work (to provide better information for assessors)
 - Maintenance of historical data
 - Better descriptive terminology (including terms to denote severity)
 - Method development (better characterization of findings to give more information on severity)

Method development as a tool for reducing the need to classify as Grey-Zone

Examination of the rabbit heart

Interventricular septal defect

- viewed from frontal section of unopened heart

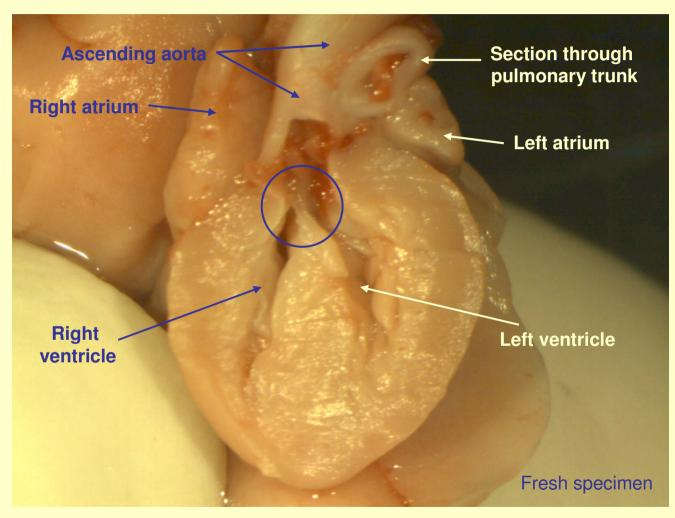

Rabbit

Rabbit, Day 28/29 of pregnancy

Routine heart sections caudal → cranial direction, right ventricle opened first

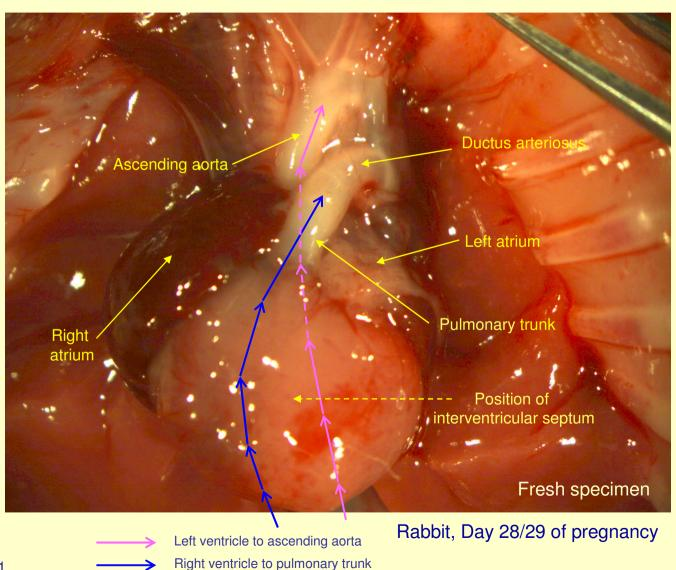

Normal left ventricle - viewed at fresh dissection

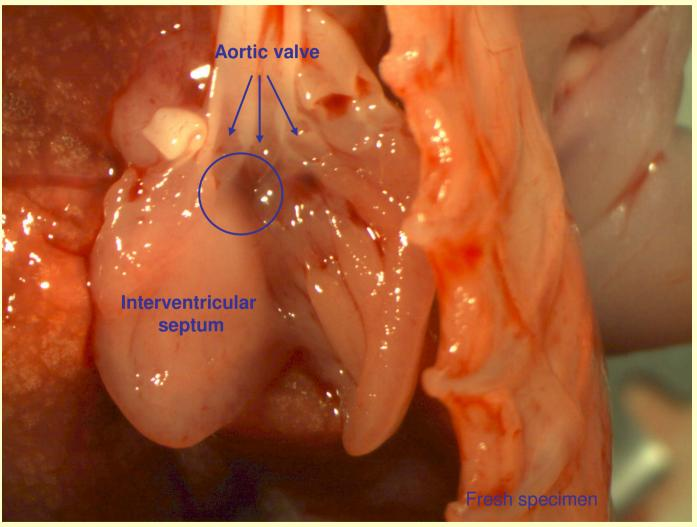



= perimembranous region

Interventricular septal "defect"

- viewed from inside left ventricle

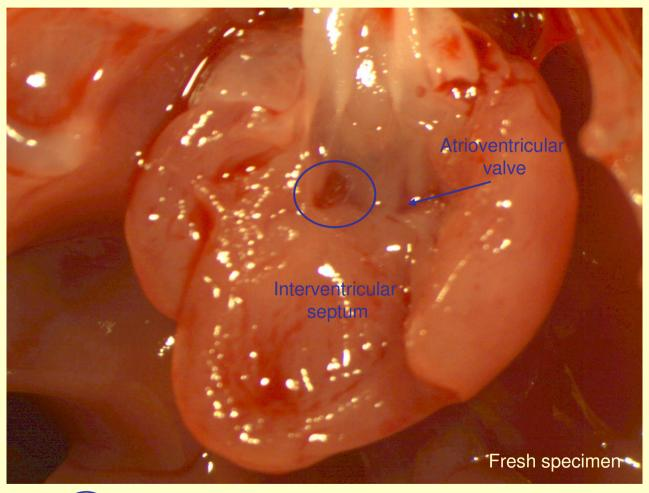



= perimembranous region

Interventricular septal "defect"

- viewed from inside left ventricle

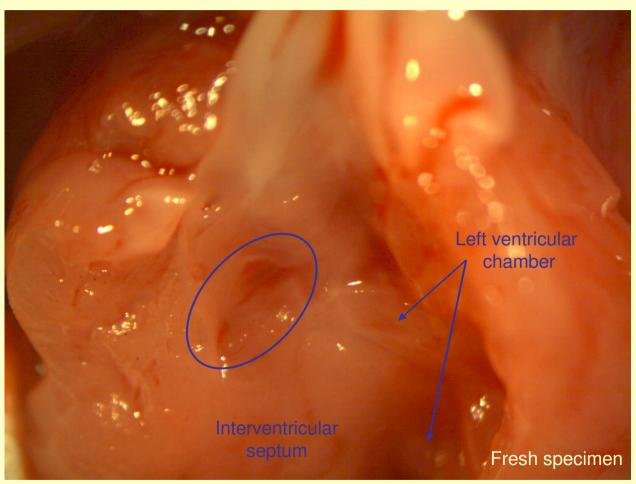

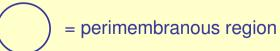

Classification

Interventricular septal defect

= malformation

Classification

Interventricular septal defect

= malformation

But:

 the numbers in controls increased so classification as a malformation became less comfortable

Considerations

- Were we damaging the hearts with the scissors?
- Were we seeing something that we thought was abnormal but was actually normal?
- Were there really so many interventricular septal defects?

What to do?

- Try to improve the technique
 - change the heart opening method (open the left chamber first)
 - less chance of damaging the left chamber
 - better visibility
 - clean the perimembranous area of the interventricular septum more carefully before examination

Routine heart sections caudal → cranial direction, left ventricle opened first

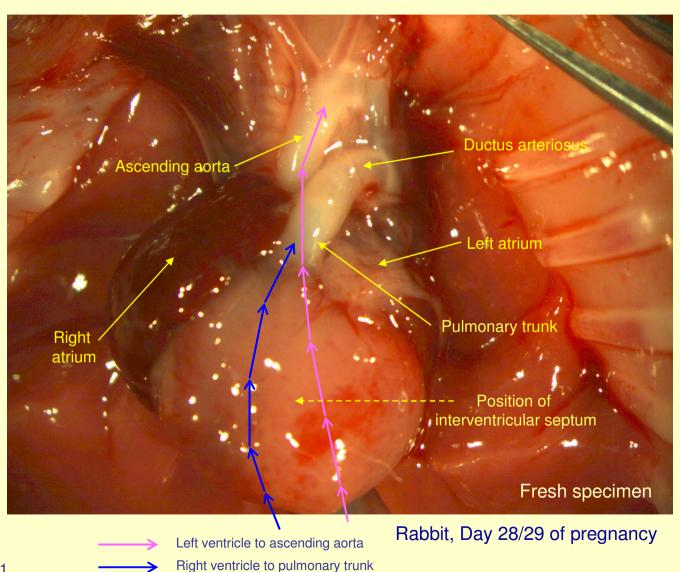

Normal left ventricle - viewed at fresh dissection

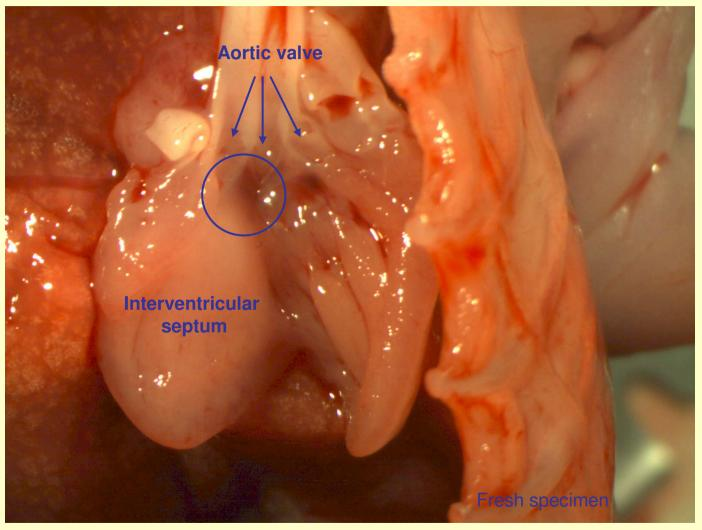



= perimembranous region

Interventricular septal "defect"

- viewed from inside left ventricle

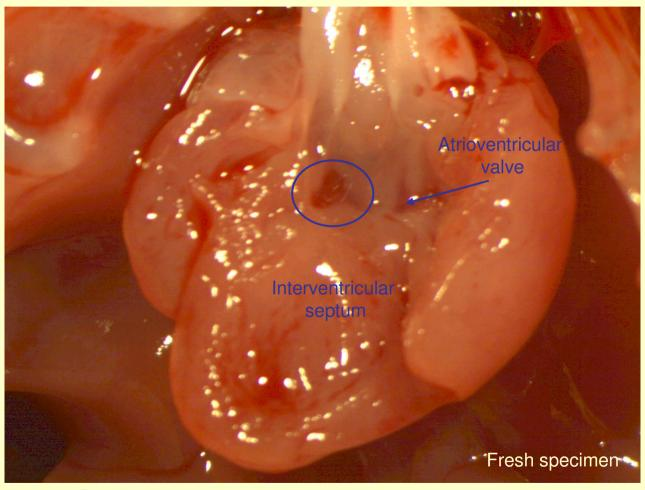



= perimembranous region

Interventricular septal "defect"

- viewed from inside left ventricle

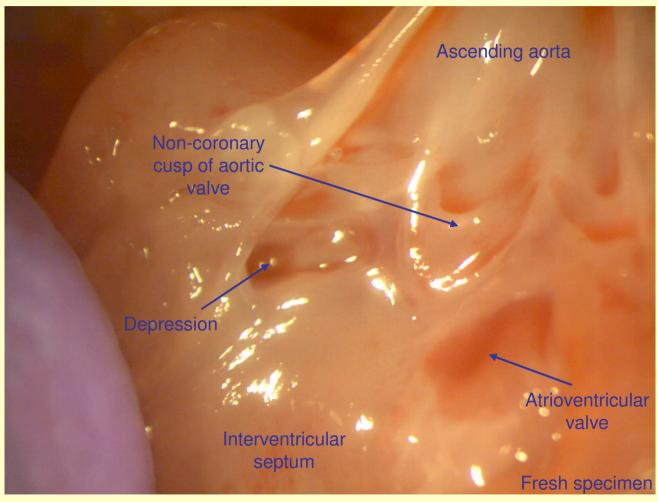

Rabbit, Day 28/29 of pregnancy

Interventricular septal 'defect'

- viewed from inside left ventricle

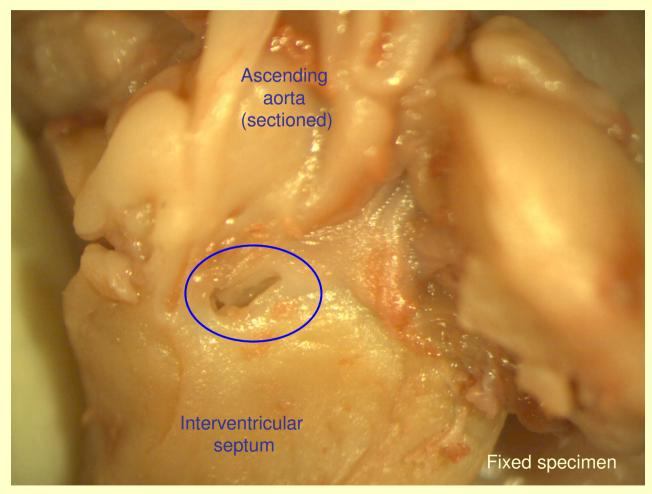

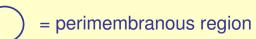

Interventricular septal "defect"

- viewed from inside left ventricle

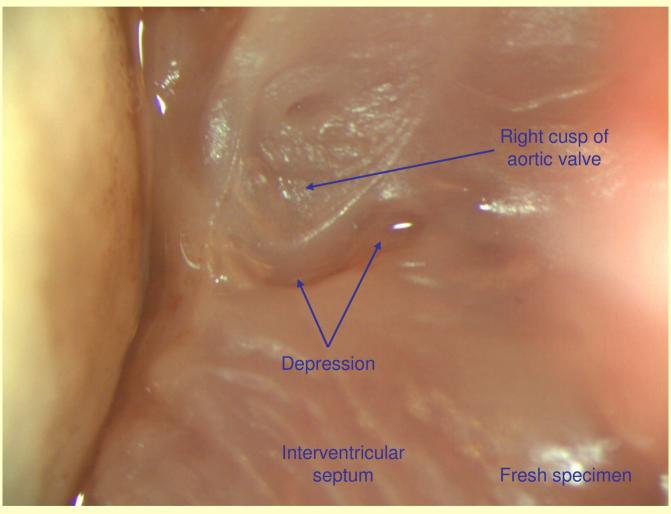

Rabbit, Day 28/29 of pregnancy

The numbers increased even more and they clearly were not damaged

We were in the Grey-Zone

What to do next?

Try to improve the technique further

 fix some hearts after fresh examination ('normal', and with abnormal findings) and section the interventricular septum at the point of the lesion

Normal septum

- viewed from frontal section through opened heart

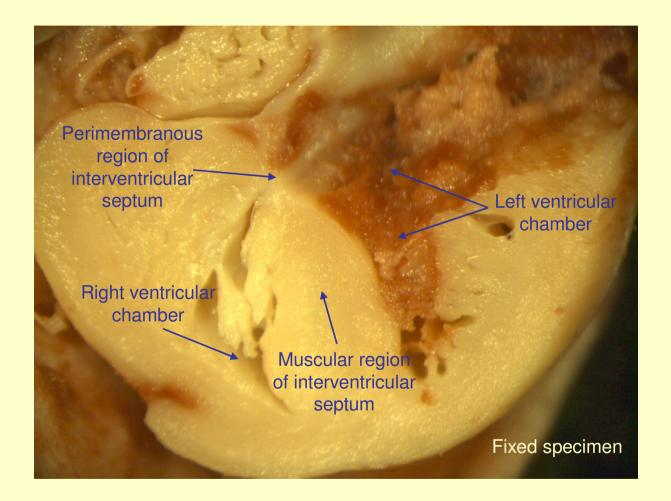

Normal perimembranous septum

- viewed from frontal section through opened heart

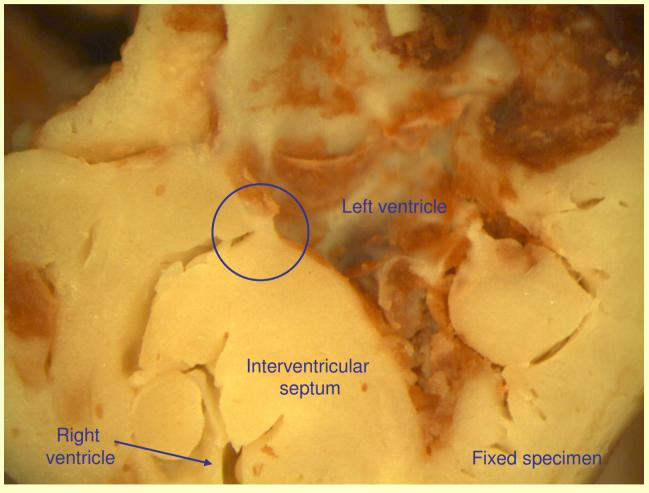



= perimembranous septum

Interventricular septal 'defect'

- viewed from inside left ventricle

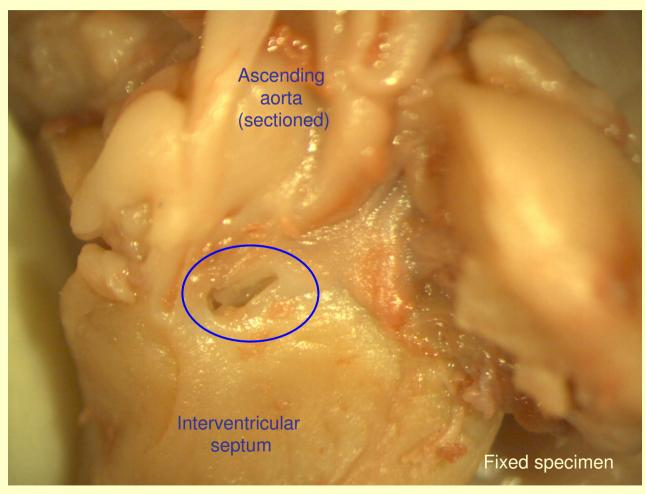

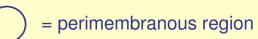

Diverticulum

viewed from frontal section through opened heart

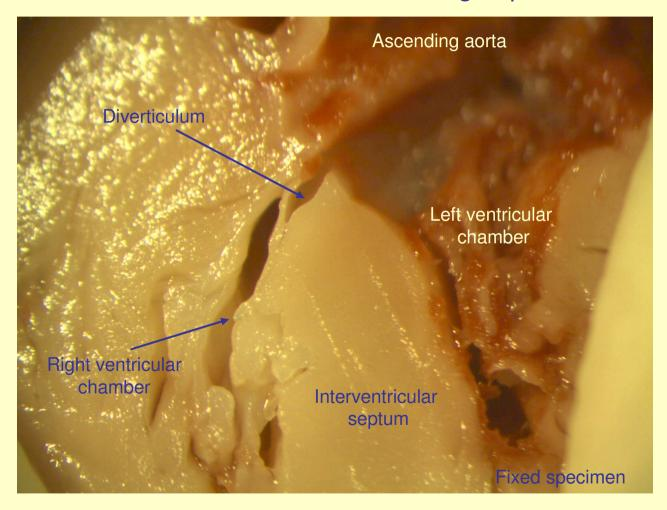

Rabbit, Day 28/29 of pregnancy

Diverticulum

viewed from frontal section through opened heart

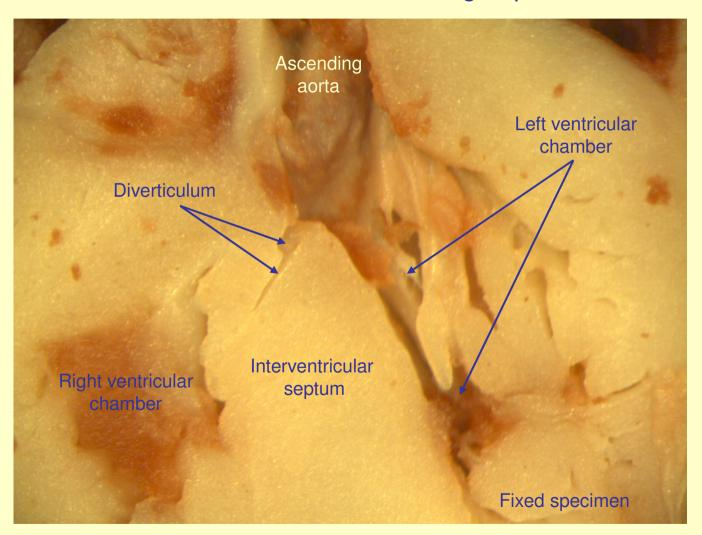

Interventricular septal "defects"

- viewed from inside left ventricle

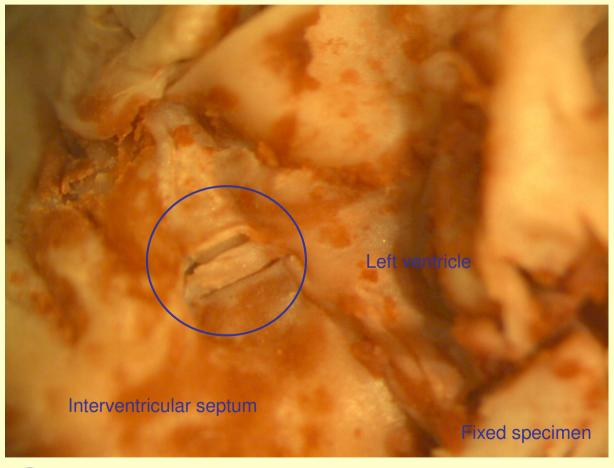

= perimembranous region

Diverticula

viewed from frontal section through opened heart

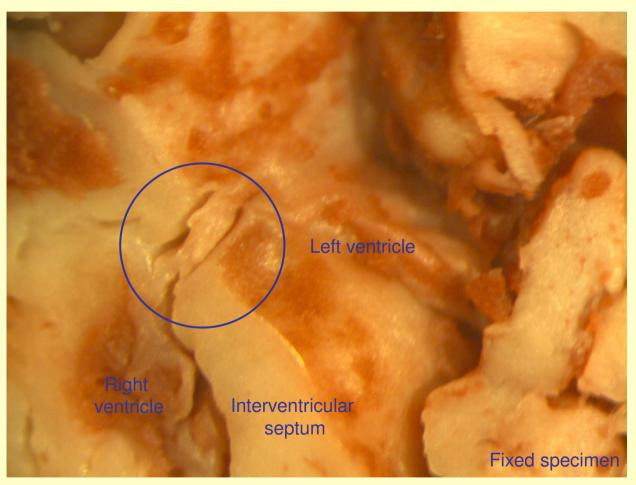

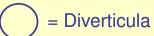

Rabbit, Day 28/29 of pregnancy

Small interventricular septal defect

viewed from frontal section through opened heart

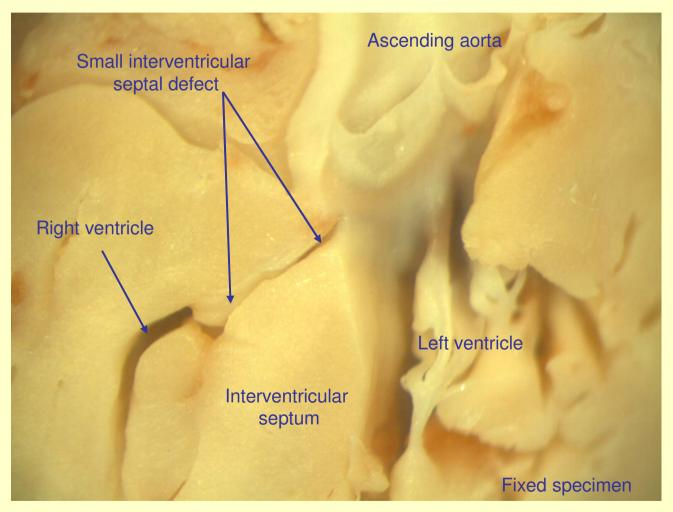

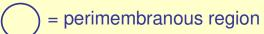

Small interventricular septal defect

viewed from frontal section through opened heart

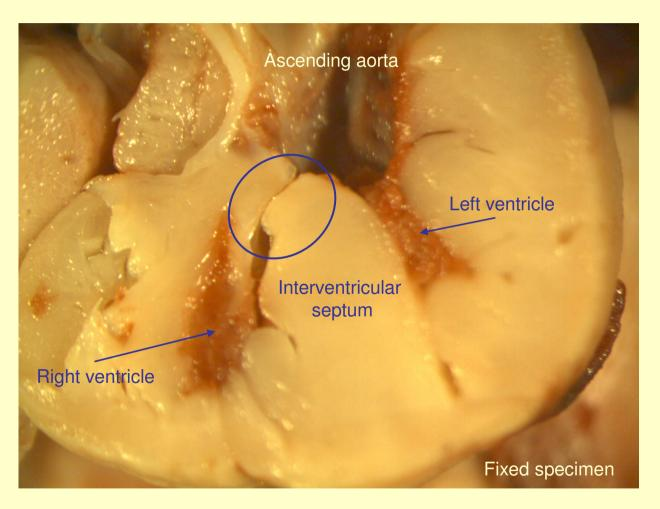

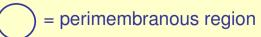

Classification

Diverticulum perimembranous region and

Small interventricular septal defect perimembranous region

= Variation

Interventricular septal defect

viewed from frontal section through opened heart

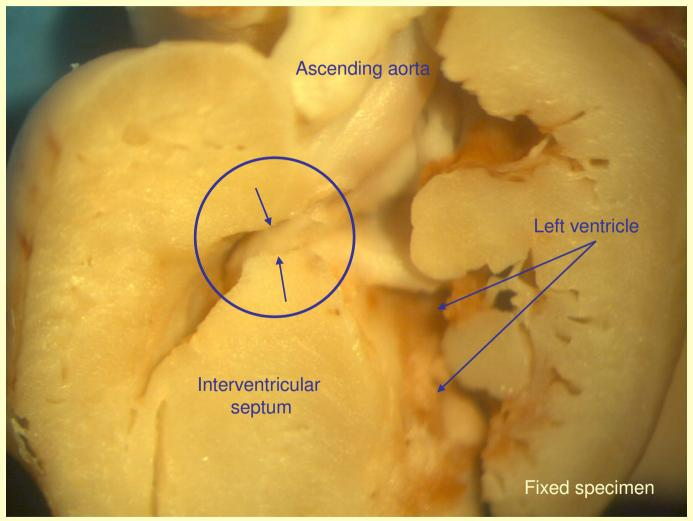

Interventricular septal defects, perimembranous and muscular

viewed from frontal section through opened heart

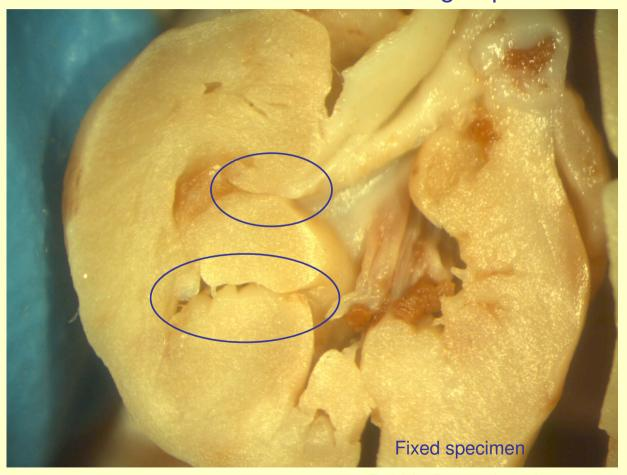

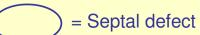

Rabbit, Day 28/29 of pregnancy

Classification

Interventricular septal defect muscular region

= Malformation

By developing our lab method, we have gained more information on potential adversity and thus avoided the Grey-Zone

Classifications

Fresh examination:

Depression perimembranous region = variation

Fixed examination:

Diverticulum perimembranous region = variation

Small interventricular septal defect perimembranous region = variation

Interventricular septal defect muscular region = malformation

Solomon HM et al (1997)

Spontaneous and Induced Alterations in the Cardiac Membranous Ventricular Septum of Fetal, Weanling and Adult Rats

Teratology 55:185 to 194

RC March 2011

Acknowledgement

Harlan Laboratories, Switzerland

Discussion of external and visceral Grey-Zone anomalies:

Reclassification due to new knowledge

Berlin 2011